



ISSN:0976-3031

Available Online at <http://www.recentscientific.com>

CODEN: IJRSFP (USA)

International Journal of Recent Scientific Research
Vol. 10, Issue, 12(A), pp. 36230-36232, December, 2019

**International Journal of
Recent Scientific
Research**

DOI: 10.24327/IJRSR

Research Article

INTRA-ARTICULAR INJECTION OF AN EXTRACELLULAR VESICLE ISOLATE PRODUCT TO TREAT HIP OSTEOARTHRITIS

Mitchell B Sheinkop M.D and Maxwell Dordevic

1565 N LaSalle Dr Chicago, IL 60610

DOI: <http://dx.doi.org/10.24327/ijrsr.2019.1012.4884>

ARTICLE INFO

Article History:

Received 6th September, 2019

Received in revised form 15th October, 2019

Accepted 12th November, 2019

Published online 28th December, 2019

Key Words:

Mesenchymal Stem Cell; Exosomes;
Extracellular Vesicle; Hip Osteoarthritis

ABSTRACT

This case report will introduce the concept of using an acellular mesenchymal stem cell (MSC) derived extracellular vesicle isolate product (EVIP) containing active growth factors (GFs) and exosomes to treat hip osteoarthritis (OA) as well as the rationale of why acellular may replace all current cellular biologic therapies both autogenous and allogeneic presently in use.

Copyright © Mitchell B Sheinkop and Maxwell Dordevic, 2019, this is an open-access article distributed under the terms of the Creative Commons Attribution License, which permits unrestricted use, distribution and reproduction in any medium, provided the original work is properly cited.

INTRODUCTION

Hip osteoarthritis (OA) has demonstrated, in both cadaver and radiographic studies, to affect up to 55 million patients over the age of 60.¹ Patients with hip OA have pain, crepitus, loss of motion, and decreased ability to weight bear or ambulate. Limiting the ability to ambulate severely impairs activities of daily living. The nonsurgical treatments for hip OA according to the American Academy of Orthopedic Surgeons (AAOS), include weight loss, gentle exercise, and the use of non-steroidal anti-inflammatory medications. The surgical treatment for hip OA is total hip arthroplasty (THA).² The AAOS does not recommend hip arthroscopy or the use of any Hyaluronic Acid injections.

Over the last few years, it has become increasingly understood by researchers and clinicians that the clinical efficacy of utilizing mesenchymal stem cells (MSCs) to treat osteoarthritis (OA) is not dependent on the cells differentiating into articular cartilage but entirely on their paracrine release of growth factors (GFs) and exosomes. Living MSCs are not required to accomplish the release of GFs and exosomes into an arthritic joint.^{22,23} This case report will introduce the concept of using an acellular MSC derived extracellular vesicle isolate product (EVIP) containing active growth factors and exosomes to treat hip OA as well as the rationale of why acellular may

replace all current cellular biologic therapies both autogenous and allogeneic presently in use.

MATERIALS AND METHODS

This is a case report of an EVIP injection for the treatment of hip osteoarthritis. OA is defined by swelling, pain, and stiffness in the hip joint. Symptoms are typically worsened by weight-bearing and ambulation. Radiographs and MRI scanning were used to grade osteoarthritis of the hip joint from one to four using the Kellgren-Lawrence scale.¹²

The patient is a 63-year-old retired Chicago Fireman. He presented with increasing pain in the left groin and a progressive loss of ability to continue his daily health club fitness routine. He experienced a progressive loss of hip mobility. MRI scanning and radiographs of the left hip joint were compatible with Kellgren-Lawrence Grade 3 osteoarthritic changes of the left hip joint. On physical examination, he had an antalgic limp and a positive Trendelenburg sign. Passive ROM of the hip joint was associated with the reproduction of severe groin pain, crepitus, and a loss of internal rotation. The patient had a BMI of 27. NSAIDs had failed to provide adequate pain relief. The patient was seriously considering total hip arthroplasty. In an attempt to avoid surgery, he elected to

*Corresponding author: Maxwell Dordevic
1565 N LaSalle Dr Chicago, IL 60610

have an injection of an EVIP containing active GFs and exosomes into his hip.

Radiographs of pelvis are shown in Figure 1. This x-ray shows a normal right hip and grade three OA hip on the left.



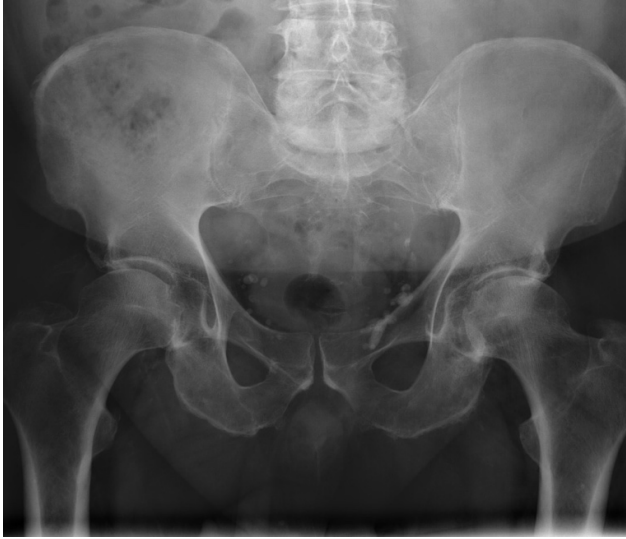

The left hip was sterilized with betadine skin prep. A 20-gauge spinal needle was placed through an anterolateral approach into the hip joint. Needle placement was verified by fluoroscopy. At this point, 2cc of the frozen EVIP (ExoFlo-Direct Biologics, St. Louis MO) was thawed to room temperature and placed into the joint. The patient was put on restricted physical activity for one week following the procedure. A passive, low-resistance range of motion was encouraged immediately. The patient returned to full activities at two weeks.

CLINICAL RESULTS

At the three-month follow-up, the patient had returned to his previous fitness routine without limitation. He is no longer limited in his exercise profile and has enjoyed the return of a functional pain-free hip ROM. He has returned to full activities without restrictions.

DISCUSSION

The hip is a di-artrodial joint with a synovial lining and a joint capsule. The synovial capsule contains numerous synovial MSCs (more than those found in bone marrow or adipose tissue). These MSCs have more chondrogenic potential than bone or adipose MSCs.^{8,9} During the development of OA, pro-inflammatory growth factors are produced by these synovial MSCs. This creates a chronically inflamed, painful joint environment. Bone marrow concentrate (BMC) contains on average only about 2,500 MSCs per cc.²⁴ Despite the incredibly small number of MSCs found in BMC; there is an extensive amount of literature reporting the clinical efficacy in animals and humans using BMC for the treatment of OA.³⁻¹⁷ This effect cannot be dependent upon BMC/MS cell survival or differentiation. This effectiveness must be from the release of acellular paracrine factors. The future of the biologic treatment of OA will be the utilization of acellular MSC derived growth factors and especially exosomes.

The exosome is a tiny 30 to 150 nanometer-sized (1 billionth of a meter) bi-phospholipid membrane-enclosed structure created by the Golgi body or apparatus. An MSC (12 to 18 microns) is 1,000 times larger than an exosome. The diameter of a hair is 80,000 nanometers. Exosomes contain growth factors, signaling lipids, and microand messenger RNA. The RNA contents within exosomes mediate most of their anti-inflammatory effects. The RNA is placed into an exosome along with numerous peptide growth factors. These paracrine factors can be placed into any joint in concentrations of 100,000 or more times that of any cellular MSC treatment. These growth factor proteins and exosomes will function in a paracrine fashion to both, directly and indirectly alter the inflammatory environment of any painful arthritic joint back to a normal non-painful physiologic environment.

Future acellular treatment of OA will involve a two-front attack. First, highly concentrated anti-inflammatory MSC derived growth factors are injected into an arthritic joint. These growth factors will enter the nucleus of the recipient synovial MSC. The EVIP growth factors will stimulate the transcription of mRNA containing instructions for the production of continuous anti-inflammatory secretomes, chemokines, and cytokines. These will be released from the recipient synovial MSC into the synovial fluid. Second, the highly concentrated exosomes from the EVIP will enter recipient synovial MSCs to deliver their mRNA. This mRNA will undergo direct translation in the recipient synovial MSC ribosomes to produce anti-inflammatory secretomes, cytokines, and chemokines.

These salubrious effects could last months or years. This acellular biologic treatment can all be achieved with a single arthritic joint injection, without requiring the morbidity and cost of obtaining autogenous MSCs. The future of regenerative medicine in orthopedics and spine may well be the utilization of highly concentrated acellular MSC derived growth factors and especially exosomes.¹⁸⁻²¹

References

1. Osteoarthritis health center –hip osteoarthritis. Webmd: osteoarthritis of the hip.
2. J Michael Wiater MD, Stuart J Fischer MD. Arthritis of the hip– American Academy of Orthopedic Surgeons. <http://orthoinfo.aaos.org/topic.cfm?topic=a0022> (Retrieved 1-20-14)
3. Black LL, Gaynor J, Gahring D, *et al.* Effect of adipose-derived mesenchymal stem and regenerative cells on lameness in dogs with chronic osteoarthritis of the coxofemoral joints: a randomized, double-blinded, multicenter, controlled trial. *Vet Ther* 2007;8:272-84.
4. Black LL, Gaynor J, Adams C, *et al.* Effect of intraarticular injection of autologous adipose-derived mesenchymal stem and regenerative cells on clinical signs of chronic osteoarthritis of the elbow joint in dogs. *Vet Ther* 2008;9:192-200.
5. Guericco A, Di Marco P, Casella S, *et al.* Production of canine mesenchymal stem cells from adipose tissue and their application in dogs with chronic osteoarthritis of the humeroradial joints. *Cell Biol Int* 2012;36:189-94.
6. Mokbel A, El-Tookhy O, Shamaa AA, *et al.* Homing and efficacy of intra-articular injection of autologous

- mesenchymal stem cells in experimental chondral defects in dogs. *Clin Exp Rheumatol*2011;29:275-84.
7. Feng G *et al.* Transplantation of mesenchymal stem cells and nucleus pulposus cells in a degenerative disc model in rabbits: a comparison of 2 cell types as potential candidates for disc regeneration. *J Neurosurgery Spine*2011;14:322-9.
 8. Hiyama A, Mochida J, Iwashina T, Omi H, Watanabe T, Serigano K, Tamura F, Sakai D. Transplantation of mesenchymal stem cells in a canine disc degeneration model. *J Orthop Res*2008;26:589-600.
 9. Chang CH, Huo TF, Lin FH, *et al.* Tissue engineering-based cartilage repair with mesenchymal stem cells in a porcine model. *J Orthop Res*2011;29:1874-80.
 10. Murphy JM, Fink DJ, Hunziker EB, *et al.* Stem cell therapy in a caprine model of osteoarthritis. *Arthritis Rheum*2003;48:3464-74.
 11. Lee KB, Hui JH, Song IC, *et al.* Injectable mesenchymal stem cell therapy for large cartilage defects-a porcine model. *Stem Cells*2007;25:2964-71.
 12. Kellgren J, Lawrence J. Radiological assessment of Osteo-Arthrosis. *Ann Rheum Dis* Dec 1957;16(4):494-502.
 13. <http://www.vet-stem.com/images/QH%20Racing%20Journal.pdf>. The American Quarter Horse Racing Journal: Stem Cell Therapy.
 14. Ferris DD (2009) Clinical follow-up of horses treated with bone marrow-derived mesenchymal stem cells for musculoskeletal lesions [power point]. Retrieved from: <http://www.cabdirect.org/abstracts/20103149409.html;jsessionid=C544E4015FD63F4F59F7F32D5AFEEBA5>
 15. Smith RKW. Mesenchymal Stem Cell Therapy in Equine Tendinopathy. *Disabil Rehabil* (2008) 30:20-22, 1752-1758
 16. Smith RKW, Korda M, Blunn GW, Goodship AE (2003) Isolation and implantation of autologous equine mesenchymal stem cells from bone marrow into the superficial digital flexor tendon as a potential novel treatment. *Equine Veterinary Journal*, 35:99-102. doi: 10.2746/042516403775467388
 17. Frisbie DD, Smith RKW (2010) Clinical update on the use of mesenchymal stem cells in equine orthopaedics. *Equine Veterinary Journal*, 42:86-9. doi: 10.2746/042516409X477263
 18. Li Z, Wang Y, Xiao K, Weng X. Emerging Role of Exosomes in the Joint Diseases. *Cellular Physiology and Biochemistry*, 2018
 19. Chang Y, Wu K, Harn H. Exosomes and Stem Cells in Degenerative Disease Diagnosis and Therapy. *Cell Transplantation*, 4/25 2018
 20. Cheng L, Zhang K, Wu S, Cui M, Xu T. Focus on Mesenchymal Stem Cell-Derived Exosomes: Opportunities and Challenges in Cell-Free Therapy. *Stem Cells International* 2017;12/19
 21. Zhang S, Chuah SJ, *et al.*, MSC Exosomes Mediate Cartilage Repair by Enhancing Proliferation, Attenuating Apoptosis and Modulating Immune Reactivity. *Biomaterials*, Vol. 156, Feb. 2018, p.16-27
 22. Caplan AI, Correa D. The MSC: An injury drugstore. *Cell Stem Cell* 2011;9: 11–15.
 23. Caplan AI, Dennis JE. Mesenchymal stem cells as trophic mediators. *J Cell Biochem*2006;98: 1076–1084.
 24. Pettine KA, Murphy MB, Suzuki RK, Sand TT (2015) Percutaneous injection of Autologous bone marrow concentrate significantly reduces lumbar discogenic pain through twelve months. *Stem Cells* 33:146-156.

How to cite this article:

Mitchell B Sheinkop and Maxwell Dordevic.2019, Intra-Articular Injection of An Extracellular Vesicle Isolate Product to Treat Hip Osteoarthritis. *Int J Recent Sci Res.* 10(12), pp. 36230-36232. DOI: <http://dx.doi.org/10.24327/ijrsr.2019.1012.4884>
